

# Reumatología Clínica



www.reumatologiaclinica.org

# **Original Article**

# Treating severe systemic lupus erythematosus with rituximab. An open study

Carlos Abud-Mendoza, <sup>a</sup>, Ricardo Moreno-Valdés, <sup>a</sup> Enrique Cuevas-Orta, <sup>a</sup> Antonio Borjas, <sup>a</sup> Francisco Aranda, <sup>a</sup> Fedra Irazoque, <sup>b</sup> Lilia Andrade, <sup>b</sup> M. Vigna-Pérez, <sup>c</sup> and R. González-Amaro <sup>c</sup>

- a Unidad Regional de Reumatología y Osteoporosis, Facultad de Medicina y Hospital Central "Dr. Ignacio Morones Prieto," San Luis Potosí, S.L.P., Mexico
- <sup>b</sup> Servicio de Reumatología, Hospital General "20 de Noviembre," ISSSTE, México, D.F., Mexico
- <sup>c</sup> Servicio de Inmunología, Facultad de Medicina, UASLP, San Luis Potosí, S.L.P., Mexico

#### ARTICLE INFO

Article history: Received June 16, 2008 Accepted September 25, 2008 Online May 6, 2009

Keywords:
Systemic lupus erythematosus
Anti-CD20
Lupus nephritis
Neuropsychiatric involvement
Transverse myelitis
Massive pulmonary hemorrhage
Immunosuppressive therapy

Palabras clave:
Lupus eritematoso sistémico
Anticuerpo monoclonal
Nefropatía lúpica
Manifestaciones neuropsiquiátricas
Mielitis transversa
Hemorragia pulmonar masiva
Terapia inmunosupresora

#### ABSTRACT

Systemic lupus erythematosus (SLE) is an autoimmune disease that may be associated to high morbidity and mortality. Disease course is variable and unpredictable and although the prognosis and survival of these patients has dramatically improved, treatment of severe multiorganic organic affection in this condition remains a therapeutic challenge. Since B lymphocytes have an important role in the pathogenesis of SLE, it is expected that the targeting of these cells exerts a significant therapeutic effect in SLE patients with severe multiorganic manifestations. In an open clinical trial, we have explored the therapeutic potential of rituximab (an anti-CD20 monoclonal antibody) administration in SLE patients with severe nephritis (n=22) or neuropsychiatric manifestations (n=6) or massive pulmonary hemorrhage (n=3). In most cases, we observed significant improvement in both clinical and laboratory parameters, with good tolerance and few side effects. Thus, patients with severe lupus nephritis showed improvement in disease activity (MEX-SLEDAI index) with a significant reduction (P<.05), as well as proteinuria in most of them (from 3710 g/L to 1786 g/L, P<.05); patients with serious neurologic involvement had complete remission of their manifestations; but those with pulmonary massive hemorrhage did not have any response. Rituximab could have an important therapeutic potential in severe SLE, and that it is necessary to carry out a controlled blinded clinical trial to further support this point

© 2008 Elsevier España, S.L. All rights reserved.

## Tratamiento del lupus eritematoso severo con rituximab. Un estudio abierto

RESUMEN

El lupus eritematoso sistémico es un padecimiento con bases autoinmunes que puede asociarse a elevada morbilidad y mortalidad. El curso es variable e impredecible, y aunque el pronóstico y la supervivencia de los pacientes han mejorado importantemente, la afección multiorgánica puede representar un reto terapéutico. Dado que los linfocitos B tienen un papel protagónico en esta enfermedad, es esperable que como blanco del tratamiento, pueda resultar en un efecto terapéutico significativo en el lupus eritematoso. En este estudio clínico abierto, exploramos el potencial terapéutico de la administración de rituximab (un anticuerpo monoclonal) en pacientes con lupus grave: nefropatía (n=422), manifestaciones neuropsiquiátricas (n=6) o hemorragia pulmonar masiva (n=3). En la mayoría de los pacientes, observamos mejoría significativa, tanto en los parámetros clínicos como de laboratorio y gabinete, con buena tolerancia y pocos eventos adversos. De tal manera que los pacientes con nefropatía lúpica grave mostraron disminución significativa de la actividad de la enfermedad (MEX-SLEDAI) (p < 0,05), también en los niveles de proteinuria (de 3.710 g/l a 1.786 g/l, p < 0,05); los pacientes con afección neurológica grave tuvieron remisión completa de sus manifestaciones, aunque en aquellos con hemorragia pulmonar masiva no observamos respuesta alguna. Rituximab pudiera tener un importante potencial terapéutico en los pacientes con lupus grave; es necesario realizar un estudio clínico doble ciego, controlado a largo plazo, que ratifique nuestros hallazgos.

© 2008 Elsevier España, S.L. Todos los derechos reservados.

#### Introduction

Systemic lupus erythematosus (SLE) is a multiorganic autoimmune disease with heterogeneous clinical manifestations and unpredictable disease course.¹ Although the prognosis and survival of SLE patients have dramatically improved, the treatment of severe multiorganic

<sup>\*</sup> Corresponding author. E-mail address: c\_abud@hotmail.com (C. Abud-Mendoza).

affectation remains as a therapeutic challenge.<sup>1,2</sup> Severe nephritis, transverse myelitis and massive pulmonary hemorrhage are 3 of the most serious manifestations of SLE. These conditions are associated with high morbidity and mortality, including those events that are consequence of the immunosuppressive therapy.<sup>1,4</sup>

Different abnormalities of T and B lymphocytes are involved in the pathogenesis of SLE.5-9 B lymphocytes synthesize several cytokines involved in the pathogenesis of SLE (including IL-10), have an important role as antigen presenting cells, and are the source of the different auto-antibodies detected in these patients. 10,11 Therefore, B lymphocytes have been considered as a good therapeutic target in SLE.12,13 Rituximab is a chimeric monoclonal antibody, with human IgG1 and kappa light chain constant domains, and mouse variable regions from a mouse hybridoma producing an anti-human CD20 antibody.<sup>14,15</sup> CD20 is expressed by immature and mature B lymphocytes, but not by early B cell precursors or plasma cells. This biological agent causes B-cell depletion in vivo, inducing complement and antibody dependent cellular toxicity as well as antibody mediated apoptosis.<sup>16</sup> Interestingly, administration of rituximab does not seem to have a significant effect on serum immunoglobulin levels, but its administration could be associated with diminution of autoantibody levels.17,18

There are different preliminary studies on the therapy of SLE and other autoimmune diseases with rituximab.<sup>19-24</sup> In this regard, it has been reported that this biological agent seems to induce clinical improvement and diminution of the abnormalities found in B lymphocytes in patients with this condition.<sup>25-28</sup> In addition, we have previously found that the addition of rituximab to the immunosuppressive therapy of patients with refractory lupus nephritis resulted in a marked improvement in both, renal function and disease activity.<sup>29</sup> Furthermore, it has been reported that rituximab therapy of SLE patients is associated with diminution of activation markers of T lymphocytes, including the expression of CD40L, as well as with a significant effect on the levels and function of T regulatory cells, and the induction of T cell apoptosis.<sup>29,30</sup>

In an open clinical trial we have explored the possible therapeutic effect of rituximab in SLE patients with severe manifestations, specifically with severe nephritis or CNS affectation or massive pulmonary hemorrhage. Our data strongly suggest that rituximab exerts an important beneficial effect in most of these patients. In our previous report we emphasize that patients with severe nephritis (type IV: 18, type III and type V: 2) had improvement of levels and function of T regulatory cells and induction of T cell apoptosis, immunological facts which could explain the clinical response to diverse dosages of rituximab in spite do not have increased steroids therapy or do not have used steroids. In this paper we show our clinical data of this group of patients, besides 2 additional groups, one of them with very serious neurological affectation and the other one, 3 patients with massive pulmonary hemorrhage.

## Patients and methods

Thirty-one SLE patients with severe disease, and in most of them refractory to conventional intensive treatment were en- rolled in a preliminary open and prospective clinical trial. Patients had severe lupus manifestations, 22 with lupus nephritis, 6 with neuropsychiatry manifestations, and 3 with massive pulmonary hemorrhage. All patients fulfilled the classification criteria of the American College of Rheumatology for the diagnosis of SLE,31 and disease activity was scored according to the MEX-SLEDAI index.32 Most of our patients with lupus nephritis had WHO type IV (18), and less frequent were type II (2) and V (2); all of them under DMARD's therapy and most with variable doses of steroids, with persistent activity, through proteinuria, urinary red or white cells or casts. Following was made with creatinine levels, diary proteinuria and creatinine clearance. Patients received rituximab 500 to 1000 mg once or twice, at

2 week intervals, and the therapeutic response was evaluated by clinical and laboratory parameters. The rituximab dosage varied because economic limitation; previously we have used low dosage of rituximab in diverse autoimmune diseases (rheumatoid arthritis, dermatomyositis, and systemic lupus erythematosus) with similar results (B cell depletion, immuneregulatory effects, and clinical response) of those reported with conventional approved doses. All patients were pretreated with dexametasone (8 mg IV) or prednisone, (40 mg, PO), and loratadine (10 mg PO). Infusion of rituximab started slowly (15 drops/min), increasing each 20 min. Because patients with renal involvement were under immunosuppressive therapy (most of them with 2 or more DMARD's) when occurred their renal exacerbation or relapse, we decided that did not necessary to increase steroid dosage and maintain without this drug in 6 of them. We included here, 2 other patient groups, one with severe central neurologic involvement and the other one with acute massive pulmonary hemorrhage, and all of these patients received high doses of metylprednisolone together. Massive pulmonary hemorrhage was defined characteristically with severe acute respiratory failure with diminution of 3 or more grams of haemoglobin without any other potential responsible causes; so, 3 patients with massive pulmonary hemorrhage diagnosis were treated with 1 g of rituximab, and additionally received methylprednisolone (at least 1 g/day for 4 days), cyclophosphamide (500 mg/m<sup>2</sup>), and azathioprine (150 mg/ day) or methotrexate (15 mg), beside diary hemodialysis. When data of an allergic reaction were detected, infusion was stopped, and hydrocortisone was administered (100 mg IV). In these cases, after a careful clinical evaluation, rituximab infusion was restarted, upon the continuous monitoring of these patients.

To evaluate differences from basal and 60 days post-rituximab therapy, we used decriptive statistical analysis and comparison media values with *t* student.

#### **Results**

We have previously reported that the addition of rituximab to the immunosuppressive therapy of patients with refractory lupus nephritis is associated with significant improvement in different clinical and laboratory parameters.<sup>29</sup> All, except 2 of them had B cell depletion with 500 to 2 g of rituximab. All patients were under intensive immune-regulatory therapy and we decided that in spite renal activity the dose of glucocorticoids remained unchanged during the study, and in six cases whose did not are with steroid therapy, these drugs were not administered, but the patients continued with their DMARD's therapy.

In the Table 1, we show the demographic characteristics of our patients with SLE and severe glomerulonephritis. As previously reported in these patients, rituximab therapy induced a significant improvement in different clinical parameters in most of them, in spite the administration of only 1.0 g of this biologic agent. It is worth mentioning that in six of these patients, no glucocorticoids additionally to those associated to rituximab infusion were administered and that in the rest of the group the dose of these anti-inflammatory drugs remained unchanged. In these patients with severe glomerulonephritis, the disease activity (MEX-SLEDAI index) significantly diminished (P<.05) as well as proteinuria, in most of them (from 3.710 g/L to 1.786 g/L, P<.05). Diminution of proteinuria occurred as early as at day 8 after the first infusion of rituximab. Creatinine clearance increased in 72% of patients, but this variation did not reach statistical significance (73 to 86 mL/ 1.73 m<sup>2</sup>), neither the apparent diminution of serum creatinine levels (0.97 to 0.78 mg/dL).

Five of our patients showed a complete remission of renal disease (defined as normal renal function, inactive sediment and proteinuria <500 mg/L), and 7 patients showed a partial renal response (stable renal function, inactive sediment and diminution of proteinuria

**Table 1**Demographic characteristics of SLE patients included in the study

Age/gender	Time of evolution	Clinical manifestations	Nephritis type/duration, years	Disease activity <sup>a</sup>	Previous therapy
41/F	15	OU, Ar, Le, Ly	IV/8	12	GC, Cyc, Aza
24/M	4	Er, Ph, Le	IV/4	10	GC, Aza, Mmf, CsA
36/F	6	Er, Ph, OU, Ar, Le, Ly	III/6	14	GC, Aza, CsA
19/M	5	Le	IV/4	8	GC, Cyc, Mmf
56/F	12	Er, Ph, OU, Se, Ar	IV/3	15	GC, Cyc, Mmf, Aza
9/M	1	Er, Ph, Se, Ar	IV/1	12	GC, Mmf, Mtx, Aza, Cyc
26/F	11	Er, Ph, OU, Se, Ar, Le	IV/4	10	GC, Mtx, Aza
31/F	16	Ph, OU, Se, Ar, CNS	IV/8	10	GC, Cyc, Lfm, Aza, Mtx, Mmf
23/F	3	Ph, OU, Se, Ar, CNS	IV/3	12	GC, Mmf, Aza, Cyc, Mtx
32/F	6	Er, Ph, OU, Ar, Ly	IV/6	8	GC, Mtx, Aza, Cyc
24/F	2	Er, Ph, OU, Se	III/2	9	GC, Mtx, Aza
27/F	13	Er, Ph, OU, Se, Ly	IV/13	19	GC, Mmf, Cyc, Aza
43/F	6	Er, Ph, Le	IV/6	9	GC, Mtx, Aza, Pdn
21/F	8	Er, Ph, OU, Se, Ly	V/8	9	GC, Mtx, Aza, Cyc, Mmf
36/F	1	Er, Ph, Ly	V/1	10	GC, Aza
25/F	1	Er, OU, Se, Ly, CNS	IV/1	11	GC, Aza, Mtx
33/F	8	Er, Ph, OU, Se, Ar, Le	IV/8	10	GC,Aza, Mtx, Mmf, Cq
28/F	3	Er, Ph, OU, Se, Le, Ly	IV/3	9	GC, Cyc, Aza, Mmf, Mtx, Cq
40/F	4	Er, Ph, OU, Se, Ar	IV/4	10	GC, Aza, Mtx
19/F	1	A, Le, Ly	IV/1	10	GC, Aza, Mtx, Mmf
24/F	4	Er, Ph, Le	IV/3	10	GC, Aza, Mtx, Mmf, Cyc
22/F	1	OU, Ar, Le, Se	IV/1	10	GC, Aza, Mtx, Mmf, Cq

Ar indicates arthritis; Aza, azathioprine; CNS, central nervous system; Cq, chloroquine; Cyc, ciclosporine; Er, erythema; GC, glucocorticoids; Le, leukopenia; Lfm, leflunomide; Ly, lymphopenia; Mmf, mycophenolate; Mtx, methotrexate; N, nephritis; OU, oral ulcers; Ph, photosensitivity; Se, serositis; SLE, systemic lupus erythematosus.

\*MEX-SLEDAI index.

>50%). Six additional patients exhibited improvement in one or several renal parameters, however the other two patients did not show improvement of any renal function parameter and had renal failure at days 60 and 90. We observed that 9/12 patients with nephrotic proteinuria had diminution >50% and in 3, the proteinuria disappeared. Longterm follow-up of these patients (2.0 years) showed that 5 of them relapsed. After an additional administration of 1.0 g of rituximab, in 3 of them a good clinical and laboratory therapeutic response was observed.

As we mentioned previously, most of patients with severe glomerulonephritis (20/22) that received rituximab had evidence of B cell depletion and only one of them had a severe and fatal infection with massive pulmonary haemorrhage associated to pulmonary histoplasmosis and arterial coronary mucormycosis. This patient was under mofetil mycophenolate therapy, and had an episode of diabetic ketoacidosis.

In our group of 6 SLE patients with severe central nervous system (Table 2) disease we observed an excellent response to rituximab therapy. In all cases no permanent damage or disability was observed, including in the 2 patients with transverse myelitis, one with meningo-encephalitis, one with cerebellar syndrome, one with hemorrhagic stroke, and one with severe choreoathetotic movements. Patients with transverse myelitis received rituximab in their second (case 1) and third (case 2) episodes, and in this last episode of the second patient who had sensitive level and distal dysesthesias, we decided do not use methylprednisolone pulses (mPDN), and in both patients, in their relapses, we did not use cyclophosphamide; both of them, had complete resolution of this severe neurologic involvement. We realized MRI studies only in their 1st myelitis presentation, and in both cases, were normal. Patient 4, had MRI totally normal, in fact she was well until 3 months after her had received rituximab 1 g, when she presented again a cerebellar affectation with ataxia and a new MRI study was also normal; she was treated with rituximab 1 g and mPDN pulses with complete resolution 15 days after and she continue healthy. The other 3 patients have had MRI abnormalities; in Fig. 1, we show some of images of MR related to patient 3, who achieve complete clinical remission and IRM normal, study that was taken 2 months after were treated with rituximab 1g; he is healthy 3 years after and is being treated with hidroxi-chloroquine and simvastatine.

The 3 female patients with massive pulmonary hemorrhage that received rituximab had a fatal course despite the concomitant administration of mPDN pulses (average, 6.0 g each), combined with cytotoxic drugs and at least 3 hemodialysis sessions. Patients received one cycle of cyclophosphamide 500 mg/m². Probably in these cases, rituximab was not a good therapy because patients died in a few days after they started with their clinical manifestations of acute severe respiratory failure. All patients had renal, dermatologic and rheumatologic affectations, besides to have positive antinuclear antibodies and two of them hypocomplementemia.

#### **Clinical examples**

1. A 9-year-old boy, with asymmetric oligoarthritis, a papular skin rash, abdominal pain, and evidence of renal disease was admitted to the emergency room. Schönlein-Henoch syndrome diagnosis was established, and prednisone 0.5 mg/kg/day improved his clinical manifestations. However, a renal biopsy showed diffuse and generalized glomerulonephritis, with crescents in 3/15 glomerulus, and immune granular deposits of IgG, IgA, IgM, C3, and C1q. An aggressive immunosuppressive therapy was started with prednisone 1.0 mg/kg/day, cyclophosphamide, azathioprine and cyclosporine, but no favorable response was observed with an enhanced proteinuria (1.25 g/L), heavy erythrocyturia, numerous casts, and a significant diminution in creatinine clearance (60 mL/min). Rituximab (0.5 g, 2 infusions, at days 1 and 15) was added to his therapy and a significant improvement in most clinical (asymptomatic) and laboratory (proteinuria of 425 mg/ L, creatinina clearance of 85 mL/min) parameters was observed. However, an active urinary sediment persists 18 months after rituximab therapy, and actually his therapy is with mycophenolate, low doses of steroids, methotrexate, statins, angiotensin inhibitors, and vitamin D. The interest to report this patient is because Schönlein-Henoch purpura is a rare SLE presentation, but in spite adequate therapy persist with glomerulonephritis activity.

**Table 2**Characteristics of SLE patients with severe neurologic manifestations included in the study

Diagnosis/evolution	Evolution	Clinical manifestations	CNS involvement	Treatment
Female, 18	4	E, Ph, OU, serositis, Ar	TM	CPM, mPDN
			TM, Op N	+ Rituximab 1 g
Female, 43	14	E, Ph, OU, serositis, Ar	CPM, T TM, MM	CPM, mPDN,
		Pulmonary hypertension, distal/	TM, MM	Mtx, statins
		esophageal sclerosis	TM, MM	Rituximab 2 g
Male, 15	2	Intense headache, fever	M-Encephalitis	mPDN, statins
		Low creatinine clearance	Rituximab 1 g	
		SLE and APL nephropathy		
Female, 15	0	Cerebellous syndrome,	Cerebellitis	mPDN, CPM,
		Polyarthritis, pericarditis,	Psycosis	statins,
		Auditory allucinations		Rituximab 1 g
Female, 25	0	Chorea, arthritis, psicosis	Choreo-athetosis	mPDN, statins
		· ·	movements, Psicosis	R Rituximab 0.5 g
Female, 31	11	E, Ph, OU, serositis, Ar	Hemorrhagic stroke	Dexa, CPM, statins

APL indicates anti-phospholipid; Ar, arthritis; CNS, central nervous system; CPM, cyclophosphamide; Dexa, dexametasone; E, erythema; MM, multiple mononeuritis; mPDN, methylprednisolone; Mtx, methotrexate; Op N, Optical neuritis, OU, oral ulcers; Ph, photosensitivity,; TM, transverse myelitis.

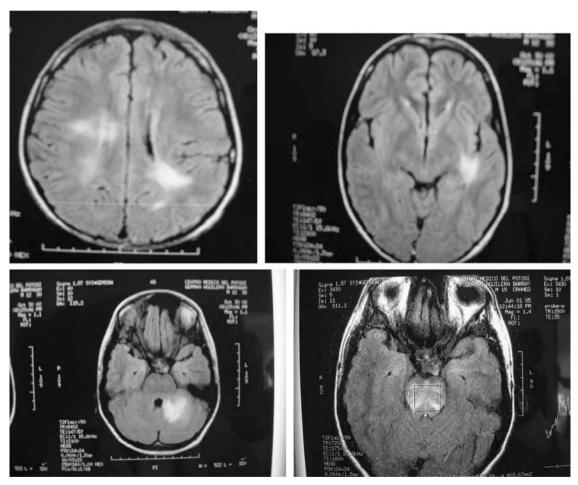

Figure. RMI with various hyperintensive lesions which disappear after therapy with rituximab (patient described above as case 4).

2. A 21-year-old female with diagnosis of SLE, and under cytotoxic therapy because type IV lupus nephritis was admitted because photosensitivity, facial erythema, polyarthralgias, myalgias, transitory pleuritic chest pain, and fever, with an active urinary sediment and 3.25 g/L of proteinuria. One week later of rituximab therapy, proteinuria fall to 1.75 g/L, and no casts or erythrocytes

were detected in a new urine examination. Two months later, most clinical manifestations significantly improved and proteinuria further fall to 300 mg/L, without any evidence of sediment active or renal activity. Long-term follow-up (2.0 years) showed that she is asymptomatic with low levels of proteinuria. This patient is an example of a good and prolonged response to depletory B cell

therapy; besides we recognized that in most of literature reports as in our group of patients anti-CD20 therapy, the response is expressed generally after 4 or more weeks. Patient came with us 8 days after with a new urine test then of various with more than 3 grams of proteinuria previously to biologic therapy mentioned.

- 3. A 26-year-old female with SLE and a previous episode of disseminated histoplasmosis (5 years ago) was admitted with photosensitivity, facial erythema, oral ulcers, pleuritic chest pain, fever, general malaise, tachycardia, thrombocyto- penic purpura, and proteinuria of 1.8 g/L. Rituximab, 1.0 g in 2 doses, was added to the immunosuppressive therapy, and 1 month later most clinical manifestations had disappeared. Nineteen months later she is asymptomatic, with normal platelet counts and no proteinuria.
- 4. A 15-year-old male with SLE and a history of encephalitis and meningitis that was treated with prednisone and complete antituberculous therapy (9 months). He had been well, but he was admitted because severe headache with an MRI showing new brain lesions (Figure), and manifestations of renal damage with a diminished creatinine clearance (70 mL/min). Methylprednisolone pulses (1 g/day for 3 days), besides 2 g of rituximab divided in 2 doses was prescribed. One month later most clinical manifestations improved, and 5 months later, the lesions seen in the MRI disappeared. At this time, a renal biopsy showed mild endothelial thickness without glomerulonephritis, with scarce granular deposits of IgG, IgM, IgA, and C3. Three years after rituximab therapy the patient remains asymptomatic, with creatinine clearance of 123 mL/min, a normal urine test, with no glucocorticoids and receiving only low doses of atorvastatine and hydroxychloroquine.

#### Discussion

Patients with SLE and severe multiorganic affectation represent a therapeutic challenge. Although we have now more efficient immunosuppressive drugs, their unspecific effect is largely associated to severe side effects. In addition, in some cases this type of nonspecific and aggressive immunosuppressive therapy is not sufficient to stop disease activity. Accordingly, a more specific immunosuppressive therapy for the treatment of different inflammatory autoimmune diseases is required, an aim that is significantly facilitated by our current knowledge of the pathogenesis of SLE. In this regard, it is evident the important role of B lymphocytes in SLE, through de synthesis of different cytokines, their involvement as antigen presenting cells, and as the source of the different auto-antibodies seen in this condition. Therefore, B lymphocytes appear to be a good specific target for novel therapies in SLE.

Rituximab is a chimerical monoclonal antibody directed against CD20, a molecule that is specifically expressed by Blymphocytes. It has been found that the administration of this antibody exerts interesting expected and unexpected effects. Thus, the long-term depletion of B cells is a well-documented effect of Rituximab administration.<sup>33</sup> In addition, we have previously reported the enhancement of regulatory T cells by Rituximab as well as the induction of T cell apoptosis by this biological agent.<sup>29</sup>

Our findings further support the previous reports on the beneficial effect of Rituxumab administration in patients with SLE, mainly in patients with severe and refractory nephropathy as well as those with CNS disease.<sup>23,34-36</sup> However, this biological agent does not seem to have a role in the therapy of the massive pulmonary hemorrhage associated to SLE, at least for the treatment of the acute, severe manifestations of this condition, potentially fatal in a few days, episodes of short time that may be do not permit the action of immune therapy including rituximab.

Most of our patients with severe lupus nephropathy had a dramatic improvement after rituximab administration. However, 2 patients showed progression to renal failure, one of them died and

the other one is in hemodyalisis. One of these patients had serious mixed acidosis conditioned by uncontrolled diabetes mellitus and an undetected infectious process. At necropsy, 2 fungal infections were detected, histoplasmosis in the lungs, and mucormycosis in a coronary artery. However, according to our study, rituximab, although is a potent inducer of B cell depletion, and show a strong anti-inflammatory/immunosuppressive effect, its administration seems to be rarely associated to serious adverse events, even when is combined with different immuno- suppressive drugs. In addition, Rituximab seems to maintain its therapeutic effect for months or even years, as we describe here, and it has been reported by others, but frequently because relapses in the cases of severe lupus nephritis we should consider a new course of this B cell depletory therapy.<sup>23–30,37</sup>

We consider that it would be of interest to assess the efficacy of rituximab as a single immunosuppressive agent for the therapy of severe SLE. We think that it is possible that, at least in some cases, rituximab alone would be able to exert a significant beneficial effect, and even, in some patients, to induce disease remission. In this regard, it is worth mentioning that in six patients of our study, the beneficial effect of rituximab was exerted without the concomitant administration of glucocorticoids. In this regard, these data suggest that glucocorticoids could be not as important in rituximab therapy of autoimmune diseases as previously thought, in particular when patients are being treated with immune-regulatory agents, and additionally if we do not increase or prescribe steroids, we will have less immunosuppressive effects associated to this therapy, but with similar efficacy. Finally, it is important to keep in mind that we performed an open preliminary trial and that our results on the apparent beneficial effect of Rituximab in severe SLE should be validated through a large controlled and blinded study.

#### References

- 1. Mills JA. Systemic lupus erythematosus. N Engl J Med. 1994;330:1871-9.
- Lu X, Gu Y, Wang Y, Chen S, Ye S. Prognostic factors of lupus myelopathy. Lupus. 2008:17:323–8.
- Hiraki LT, Benseler SM, Tyrrell PN, Hebert D, Harvey E, Silverman ED. Clinical and laboratory characteristics and long-term outcome of pediatric systemic lupus erythematosus: a longitudinal study. J Pediatr. 2008;152:550–6.
- Abud-Mendoza C, Diaz-Jouanen E, Alarcón-Segovia D. Fatal pulmonary hemorrhage in systemic lupus erythematosus. Occurrence without hemoptysis. J Rheumatol. 1985;12:558–61.
- 5. Nagy G, Koncz A, Perl A. T- and B-cell abnormalities in systemic lupus erythematosus. Crit Rev Immunol. 2005;25:123–40.
- Odendahl M, Jacobi A, Hansen A, Feist E, Hiepe F, Burmester GR, et al. Disturbed peripheral B lymphocyte homeostasis in systemic lupus erythematosus. J Immunol. 2000:165:5970–9.
- Filaci G, Bacilieri S, Fravega M, Monetti M, Contini P, Ghio M, et al. Impairment of CD8+ T suppressor cell function in patients with active systemic lupus ervthematosus. I Immunol. 2001:166:6452-7.
- Crispin JC, Martinez A, Alcocer-Varela J. Quantification of regulatory T cells inpatients with systemic lupus erythematosus. J Autoimmun. 2003;21:273–6.
- Liu MF, Wang CR, Fung LL, Wu CR. Decreased CD4+CD25+ T cells in peripheral blood of patients with systemic lupus erythematosus. Scand J Immunol. 2004;59:198–202.
- 10. Kyttaris VC, Juang YT, Tsokos GC. Immune cells and cytokines in systemic lupuserythematosus: an update. Curr Opin Rheumatol. 2005;17:518–22.
- Chan OT, Madaio MP, Shlomchik MJ. The central and multiple roles of B cells in lupus pathogenesis. Immunol Rev. 1999;169:107–21.
- 12. Looney RJ. B cells as a therapeutic target in autoimmune diseases other than rheumatoid arthritis. Rheumatology. 2005;44(S 2):13–7.
- Sabahi R, Anolik JH. B-cell-targeted therapy for systemic lupus erythematosus. Drugs. 2006;66:1933–48.
- 14. Maloney DG, Smith B, Rose A. Rituximab: mechanism of action and resistance. Semin Oncol. 2002;29(S 2):2–9.
- Cerny T, Borisch B, Introna M, Johnson P, Rose AL. Mechanism of action of rituximab. Anticancer Drugs. 2002;13(S 2):3–10.
- Schuna AA. Rituximab for the treatment of rheumatoid arthritis. Pharmacotherapy. 2007;27:1702–10.
- Edwards JC, Cambridge G, Leandro MJ. B cell depletion therapy in rheumatic disease. Best Pract Res Clin Rheumatol. 2006;20:915–28.
- Cambridge G, Isenberg DA, Edwards JC, Leandro MJ, Migone TS, Teodorescu M, et al. B cell depletion therapy in systemic lupus erythematosus: effect on autoantibody and antimicrobial antibody profiles. Arthritis Rheum. 2006;54:3612–22.
- Silverman GJ. Anti-CD20 therapy in systemic lupus erythematosus: a step closer to the clinic, Arthritis Rheum. 2005;52:371–7.

- Looney RJ, Anolik JH, Campbell D, Felgar RE, Young F, Arend LJ, et al. B cell depletion
  as a novel treatment for systemic lupus erythematosus: a phase I/II dose-escalation
  trial of rituximab. Arthritis Rheum. 2004;50(8):2580–9.
- Leandro MJ, Edwards JC, Cambridge G, Ehrenstein MR, Isenberg DA. An open study
  of B lymphocyte depletion in systemic lupus erythematosus. Arthritis Rheum.
  2002;46:2673–7.
- 22. Tanaka Y, Yamamoto K, Takeuchi T, Nishimoto N, Miyasaka N, Sumida T, et al. A multicenter phase I/II trial of rituximab for refractory systemic lupus erythematosus. Mod Rheumatol. 2007;17:191–7.
- Tokunaga M, Saito K, Kawabata D, Imura Y, Fujii T, Nakayamada S, et al. Efficacy of rituximab (anti-CD20) for refractory systemic lupus erythematosus involving the central nervous system. Ann Rheum Dis. 2007;66:470–5.
- 24. Jónsdóttir T, Gunnarsson I, Risselada A, Henriksson EW, Klareskog L, van Vollenhoven RF. Treatment of refractory SLE with rituximab plus cyclophosphamide: clinical effects, serological changes, and predictors of response. Ann Rheum Dis. 2008;67:330–4.
- Vallerskog T, Gunnarsson I, Widhe M, Risselada A, Klareskog L, van Vollenhoven R, et al. Treatment with rituximab affects both the cellular and the humoral arm of the immune system in patients with SLE. Clin Immunol. 2007;122:62–74.
- Tokunaga M, Fujii K, Saito K, Nakayamada S, Tsujimura S, Nawata M, et al. Downregulation of CD40 and CD80 on B cells in patients with life-threatening systemic lupus erythematosus after successful treatment with rituximab. Rheumatology. 2005:44:176–82.
- 27. Anolik JH, Campbell D, Felgar RE, Young F, Sanz I, Rosenblatt J, et al. The relationship of FcgammaRIIIa genotype to degree of B cell depletion by rituximab in the treatment of systemic lupus erythematosus. Arthritis Rheum. 2003;48:455–9.
- 28. Anolik JH, Barnard J, Cappione A, Pugh-Bernard AE, Felgar RE, Looney RJ, et al. Rituximab improves peripheral B cell abnormalities in human systemic lupus erythematosus. Arthritis Rheum. 2004;50:3580–90.

- 29. Vigna-Perez M, Hernández-Castro B, Paredes-Saharopulos O, Portales-Pérez D, Baranda L, Abud-Mendoza C, et al. Clinical and immunological effects of Rituximab in patients with lupus nephritis refractory to conventional therapy: a pilot study. Arthritis Res Ther. 2006;8:R83.
- 30. Sfikakis PP, Boletis JN, Lionaki S, Vigklis V, Fragiadaki KG, Iniotaki A, et al. Remission of proliferative lupus nephritis following B cell depletion therapy is preceded by down-regulation of the T cell costimulatory molecule CD40 ligand: an open-label trial. Arthritis Rheum. 2005;52:501–13.
- 31. Tan EM, Cohen AS. The 1982 revised criteria for the classification of systemic lupus erythematosus. Arthritis Rheum. 1982;25:1271–7.
- 32. Arce-Salinas A, Cardiel MH, Guzmán J, Alcocer-Varela J. Validity of retrospective disease activity assessment in systemic lupus erythematosus. J Rheumatol. 1996;23:846–9.
- 33. Ng KP, Cambridge G, Leandro MJ, Edwards JC, Ehrenstein M, Isenberg DA. B cell depletion therapy in systemic lupus erythematosus: long-term follow-up and predictors of response. Ann Rheum Dis. 2007;66:1259–62.
- 34. Weide R, Heymanns J, Pandorf A, Koppler H. Successful long-term treatment of systemic lupus erythematosus with rituximab maintenance therapy. Lupus. 2003;12:779–82.
- Gunnarsson I, Sundelin B, Jónsdóttir T, Jacobson SH, Henriksson EW, van Vollenhoven RF. Histopathologic and clinical outcome of rituximab treatment in patients with cyclophosphamide-resistant proliferative lupus nephritis. Arthritis Rheum. 2007;56:1263–72.
- 36. Teng YK, Levarht EW, Hashemi M, Bajema IM, Toes RE, Huizinga TW, et al. Immunohistochemical analysis as a means to predict responsiveness to rituximab treatment. Arthritis Rheum. 2007;56:3909–18.
- 37. Lindholm C, Börjesson-Asp K, Zendjanchi K, Sunqvist AC, Tarkowski A, Bokarewa M. Longterm clinical and immunological effects of anti-CD20 treatment in patients with refractory systemic lupus erythematosus. J Rheumatol. 2008;35:826–33.