

Reumatología Clínica

www.reumatologiaclinica.org

Letters to the editor

Osteopoichylosis: An incidental radiological finding

Osteopoiquilosis: un hallazgo radiológico casual

To the Editor:

Osteopoichylosis is an infrequent and asymptomatic bone disease that is usually and accidentally diagnosed when undergoing an x-ray study. We now present the case of a 19 year old male who underwent an x-ray of both legs which found a pattern of bilateral and symmetric osteosclerotic lesions, characteristic of this disease.

A 19 year old male with no personal or family history of interest came to the clinic due to pain and swelling of the right ankle after spontaneous entorsis. The physical examination showed signs of

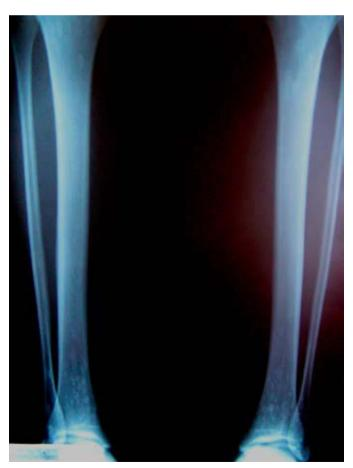

Figure 1.

inflammation and disability, with pain upon movement of the right ankle without a hematoma.

A posteroanterior x-ray of the ankle was performed, ruling out a fracture, but showing zones with an increase in radiological density, oval and well defined, small in diameter (2-4 mm), in the distal epyphiseal zone of the tibia and the fibula. In order to confirm the diagnosis, an anteroposterior of both legs was carried out where the lesions were seen to be symmetrical and affecting both the proximal and distal epyphisis of both bones (Figure).

After finding the characteristic radiological image, the patient was reinterrogated regarding possible bone pathology in the family and the answer was negative. A detailed examination of the skin in search of lesions was negative. No other test (bone scan or MRI) was performed.

Osteopoichylia or osteopoichylosis is an asymptomatic sclerous bone dysplasia, of unspecified etiology. It is more frequent in men and familiar cases have been described, with autosomal dominant heredity.¹²

In up to 25% of cases, accompanying skin lesions can be seen, receiving the name of Buschke-Ollendorff syndrome or osteodermatopoichylosis.³ Skin alterations come in the form of round or oval pale-yellow papules on the lumbar region, the buttocks, arms and muscles, with a certain symmetry, histologically being fibrocollagenous infiltrations similar to those of scleroderma.⁴

It is clinically asymptomatic and leads to no deformity or alteration of the normal bone, making the diagnosis a radiological finding^{5,6}: these typically are round or oval areas of bone sclerosis, rarely over 10 mm, symmetrical, well defined, with no cortical alteration and predominantly epyphiseal and metaphyseal in tubular bones, carpus, tarsus, pelvis and scapulae, rarely affecting the ribs, clavicles, spine and cranium. There is, therefore, polyostotic (several bones) and polytopic (several bone areas) affection.⁷

Pathologic findings are characterized by the existence of oval areas of compact bone, localized in the spongy areas, indistinguishable of lone exostosis (bone islets).

The differential diagnosis has to be performed with osteoblastic metástasis, especially when they are assymetrical or appear in patients over 40-50,6 with tuberous scelrosis and mast cells.8 A normal bone scan is used in these cases to rule out the presence of bone metastasis.

References

- 1. Fernández Aldana A, Quintana G, Rojas A, Restrepo JF, Rondón F, Sánchez Contreras A, et al. Osteopoiquilia. Estudio de 12 pacientes. REEMO. 2004;13:129-33.
- Calvo Romero JM, Lorente Moreno R, Ramos Salado JL, Romero Requena J. Osteopoiquilosis: a propósito de tres casos y revisión de la literatura. An Med Intern. 2000;17:29-31.
- 3. Álvarez Castro C, Pérez Sandoval T, Díez Álvarez E, Sánchez Bustelo A. Lesiones cutáneas en varón de 7 años. Reumatol Clin. 2006;2:210-1.
- Conde A, Feal C, Rosón E, Mayo E, Cruces M. Asociación de lesiones cutáneas y óseas. Actas Dermosifiliogr. 2004;95:408-10.
- Lagier R, Mbakop A, Bigler A. Osteopoikilosis: a radiological and pathological study. Skeletal Radiol. 1984;11:161-8.
- 6. Schena D, Germi L, Zamperetti MR, Colato C, Girolomoni G. Buschke-Ollendorff syndrome. Int J Dermatol. 2008;47:1159-61.

- 7. Carpintero P, Abad JA, Serrano P, Serrano JA, Rodríguez P, Castro L. Clinical features of ten cases of osteopoikilosis. Clin Rheumatol. 2004;23:505-8.
- Serdaroğlu M, Çapkin E, Uçüncü F, Tosun M. Case report of a patient with osteopoikilosis. Rheumatol Int. 2007;27:683-6.

Pedro Gargantilla Madera, a Emilio Pintor Holguín, b* and Benjamín Herreros Ruiz-Valdepeñasb ^aServicio de Medicina Interna, Hospital de El Escorial, Madrid, Spain ^bDepartamento de Especialidades Médicas, Universidad Europea de Madrid, Madrid, Spain

*Corresponding author.

E-mail address: emilio.pintor@uem.es (E. Pintor Holguín).

What is the importance of nutrition in rheumatoid arthritis? ¿Cuál es la importancia de la nutrición en la artritis reumatoide?

To the Editor:

Historically, nutritional therapy for rheumatoid arthritis (RA) has been very appreciated by the medical community. Moreover, it has always been a topic of great interest to patients. It follows from this that medical practitioners need information on how best to respond the patients' questions about what they should be eating in an attempt to control RA.

RA and musculoskeletal disorders are among the most common medical disorders. This disease is characterized by a chronic inflammation of the synovial tissue leading to cartilage and bone damage. Several environmental factors have been recognized as increasing the risk of developing RA and emerging scientific evidence supports the relationship between nutrition and RA. For instance, a consistent prospective, double-blind,

and randomized trial found that olive oil supplementation was associated with lower risk of RA.¹ Besides, well-designed and meta-analysis studies suggest that patients with RA should consume 3-6 g of omega 3 fatty acids (n-3) daily throughout ≥12 weeks. After taking n-3 supplements for this period, patients have reported reduction in joint pain intensity and in non-steroidal anti-inflammatory drugs dose.².³ Recently, Dawczynski et al⁴ in a randomized, double-blind, placebo-controlled and cross-over study showed that the effects of dairy products moderately supplemented with n-3 did not improve RA activity. However, the long-term consumption of dairy products acts against the cartilage and bone destruction in RA.

Concerning other nutrients, a population-based prospective study revealed that the daily intake of one glass of orange juice (containing β -cryptoxanthin, a potent anti-inflammatory component of the diet) is associated with lower risk of developing RA.⁵ In line with this, another prospective cohort study with more than 29,000 women showed that the high intake of β -cryptoxanthin, zinc supplements and diets rich in fruits and cruciferous vegetables may also be protective against RA.⁶

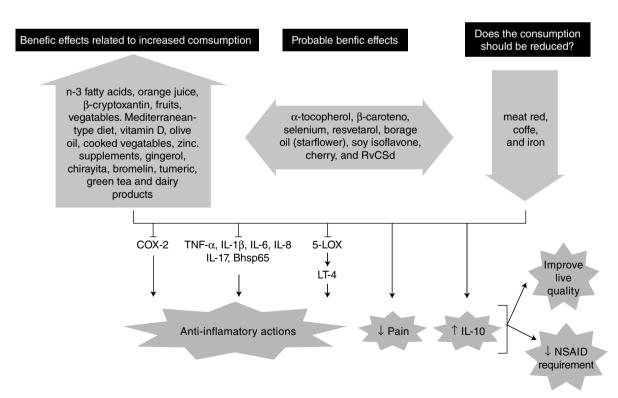

Figure 1. The possible effects of some components of the diet on the prevention and treatment of rheumatoid arthritis. COX indicates cyclooxygenase; IL, interleukin; LOX, lipoxygenase; LT, leucotriene; NSAID, non-steroidal anti-inflammatory drug; RvCSd, an oriental herbal mixture (Rv, Rhus verniciflua Stokes; C, Cinnamomum cassia; Sd, Saposhnikovia divaricata); TNF, tumor necrosis factor.