

Reumatología Clínica



www.reumatologiaclinica.org

Case Report

Walter Alberto Sifuentes Giraldo,^{a,*} María Ahijón Lana,^a Ignacio Gallego Rivera,^b Francisco Javier Bachiller Corral,^a María Luz Gámir Gámir^a

^a Servicio de Reumatología, Hospital Universitario Ramón y Cajal, Madrid, Spain^b Servicio de Radiología, Hospital Universitario Ramón y Cajal, Madrid, Spain

ARTICLE INFO

Article history: Received 19 May 2011 Accepted 5 October 2011 Available online 24 July 2012

Keywords: Hypertrophic osteoarthropathy Acro-osteolysis New bone formation Primary pulmonary hypertension

Palabras clave: Osteoartropatía hipertrófica Acro-osteolisis Neoformación ósea Hipertensión pulmonar primaria

ABSTRACT

Hypertrophic osteoarthropathy is an entity characterized by a triad of periostitis of long bones, clubbing and arthritis. Radiologically there are two patterns, one characterized by new bone formation which predominates in patients with pulmonary disease, and another by acro-osteolysis that is most frequently associated with congenital heart disease. We report the case of a 30-year-old man diagnosed with primary pulmonary hypertension for two years, developing hypertrophic osteoarthropathy with a mixed radiological pattern.

© 2011 Elsevier España, S.L. All rights reserved.

Osteoartropatía hipertrófica con acro-osteolisis y neoformación ósea en un paciente con hipertensión pulmonar primaria

RESUMEN

La osteoartropatía hipertrófica es una entidad caracterizada por la tríada de periostitis de huesos largos, acropaquias y artritis. Radiológicamente se distinguen 2 patrones; uno caracterizado por neoformación ósea que predomina en pacientes con patología pulmonar, y otro por acro-osteolisis que se asocia más frecuentemente con cardiopatías congénitas. Presentamos el caso de un varón de 30 años diagnosticado de hipertensión arterial pulmonar primaria desde los 2 años, que desarrolló una osteoartropatía hipertrófica con un patrón radiológico mixto.

© 2011 Elsevier España, S.L. Todos los derechos reservados.

Introduction

Hypertrophic osteopathy (HOA) is a disease characterized by chronic proliferative periostitis of long bones, acropachy and arthritis.^{1,2} It can be divided according to its etiology in primary HOA, with no apparent underlying cause, familial aggregation and chronic progression; and secondary, associated with lung,

Corresponding author.

cardiac, hepatic or intestinal diseases, with a tendency to bilateralism, symmetric and rapidly progressive. There are two distinct radiological patterns of HOA, one characterized by hypertrophia or bone neoformation, predominant in patients with lung disease (pneumic HOA) and which has its onset after puberty; and another with acroosteolysis, associated frequently with cyanotic congenital heart disease and which has its onset during childhood. Two variants have been seen in this last pattern, one in which the reabsorption of the distal phalanges makes them adopt a pyramidal form and another in which its massive destruction leads to the formation of flat surfaces.^{1,3} We present the case of a patient with primary pulmonary hypertension who developed HOA with a mixed radiological pattern.

[☆] Please cite this article as: Sifuentes Giraldo WA, et al. Osteoartropatía hipertrófica con acro-osteolisis y neoformación ósea en un paciente con hipertensión pulmonar primaria. Reumatol Clin. 2012;8:208–11.

E-mail address: albertosifuentesg@gmail.com (W.A. Sifuentes Giraldo).

^{2173-5743/\$ -} see front matter © 2011 Elsevier España, S.L. All rights reserved.

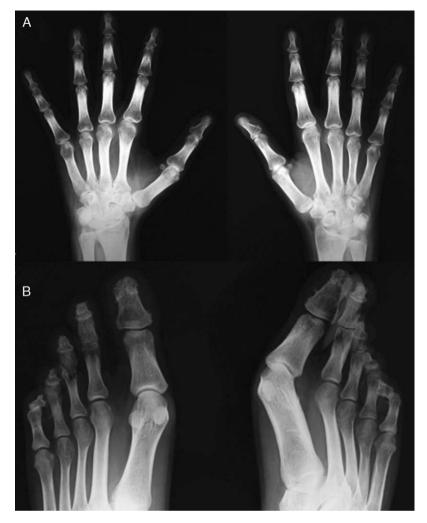

Fig. 1. Hand X-ray (A) in which there is a periosteal reaction on the radius. There is distal widening with hypertrophic changes and areas of osteolysis, with a good example on the right fourth finger. Juxtaarticular demineralization. Feet X-ray (B) observing marked destruction of the distal phalanges, some with flattened morphology and distal hypertrophy with bone proliferation. There is marked deformity of the fingers.

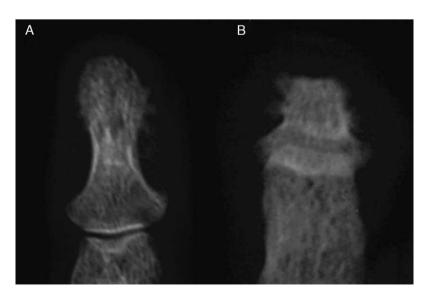

Fig. 2. Comparative image of the distal phalange of the hand (A) and foot (B); the first has proliferative changes and the second destructive changes with flattened morphology.

Clinical Presentation

The case is a 30-year-old male patient with a history of primary pulmonary hypertension without a shunt and followed by pediatric cardiology ever since. He had no other history of importance, including rheumatic disease or psoriasis. At age 29 he started presenting episodes of symmetric, additive polyarthritis which affected knees, ankles, shoulders, wrists and metacarpophalangeal joints, with important functional limitation. Physical examination found, in addition to generalized cyanosis and acropachy, no skin or nail lesions suggestive of psoriasis. Laboratory analysis found normal acute phase reactants, negative rheumatoid factor and positive low titer anti-CCP antibodies in a single determination. X-rays showed acroosteolysis of the distal phalanges of the hands and feet, severest in the latter, in which some of the phalanges adopted the form of a pyramid or had a flattened end, with important bone neoformation in both locations, especially the hands (Figs. 1 and 2). Both wrists observed, in addition to radiocarpal and intercarpal joint impingement, especially of the left side, no erosions. Long bones (tibia, peroneal, radial) had a cottony cortex and periosteal separation compatible with periostitis. A bone scyntigraphy showed moderate uptake in the distal phalanges of both hands, as well as right wrist and radium with a theoretical zone in the left semilunar.

The patient was diagnosed with pneumic HOA and treated with low dose steroid (deflazacort 6 mg/day), zoledronate (single 5 mg dose) and calcium and vitamin D supplements. He responded rapidly to treatment with remission of arthritis and steroids were suspended after a few months; he only presented a single relapse which responded after 2 weeks of treatment with no further relapses.

Discussion

This case involved a patient with underlying lung pathology of pediatric onset, who developed a late polyarthritis that led to the diagnosis of pneumic HOA. However, changes such as acroosteolysis, new bone formation and periostitis probably had a longer evolution, but because these events often have a more insidious course and patients are often asymptomatic, it is usually detected in an incidental radiological study.

Previous studies have reported that foot affection is more frequent and more severe than that of the hand,^{1,4} as in our patient. Solid and continuous periosteal reaction in the long bones is also a common finding,³ such as the one our patient presented on the tibial and radial bones.

The mixed pattern combining acroosteolysis and bone neoformation in the same patient was what called our attention, however, some studies suggest that these patterns are not mutually exclusive and constitute a continuum in which initial stages have a predominance of proliferative changes with osteolysis in late stages.¹ Another characteristic is that generally, areas of hypertrophy/osteolysis correspond with greater uptake in scyntigraphy,⁵ as seen in this case.

The patient had positive low titer anti-CCP antibodies in a single determination with no other criteria for rheumatoid arthritis nor with any compatible radiological lesions, nor did he require treatment with methotrexate or any other disease modifying drug. We have not found, in the reviewed literature, any relationship between HOA and anti-CCP positivity, thus considering a false positive case. The patient did not have any skin lesions or axial or enthesitic affection suggesting psoriatic arthritis; however, because it was a rapid onset case of polyarthritis with osteolytic and proliferative changes, psoriatic arthritis must be considered in the differential diagnosis. The mechanism that leads to bone lesions in HOA is unknown. From the histological standpoint it is characterized by an excessive deposition of collagen, endothelial hyperplasia, edema and osteoblast proliferation in the distal parts of long bones, leading to subperiostic bone neoformation.⁶ Among the factors that intervene in these changes are endothelial vascular growth factor (VEGF),⁷ reflex vagal hyperstimulation,⁸ interleukin 11,⁹ paraneoplasic growth factors,¹⁰ hormonal alterations,¹¹ circulating immune complexes,¹² antiphopholipid antibodies,¹³ alterations in platelet function¹⁴ and endothelial activation.²

Treatment of secondary HOA corresponds to that of the underlying condition (for example, correction of the heart defect, treatment of cancer or infection, etc.). Symptomatic management of HOA includes non steroidal antiinlammatory drugs and steroids for joint pain,⁶ and bisphosphonates such as pamidronate¹⁵ and zoledronate¹⁶ which control pain due to periostitis, with antiosteoclastic activity that inhibits the expression of VEGF.¹⁷ Another drug employed is octeotride which has also shown activity on VEGF.¹⁸

Ethical disclosures

Protection of human and animal subjects. The authors declare that no experiments were performed on humans or animals for this investigation.

Confidentiality of Data. The authors declare that they have followed the protocols of their work centre on the publication of patient data and that all the patients included in the study have received sufficient information and have given their informed consent in writing to participate in that study.

Right to privacy and informed consent. The authors have obtained the informed consent of the patients and /or subjects mentioned in the article. The author for correspondence is in possession of this document.

Conflicts of interest

The authors have no conflicts of interest to declare.

References

- Joseph B, Chacko V. Acro-osteolysis associated with hypertrophic pulmonary osteoarthropathy and pachydermoperiostosis. Radiology. 1985;154:343–4.
- Martínez-Lavín M. Hypertrophic osteoarthropathy. Curr Opin Rheumatol. 1997;9:83–6.
- Pineda C, Fonseca C, Martínez-Lavín M. The spectrum of soft tissue and skeletal abnormalities of hypertrophic osteoarthropathy. J Rheumatol. 1990;17:626–33.
- Pineda CJ, Guerra J, Weisman MH, Resnick D, Martínez-Lavin M. The skeletal manifestations of clubbing: a study in patients with cyanotic congenital heart disease and hypertrophic osteoarthropathy. Semin Arthritis Rheum. 1985;14:263–73.
- Gómez N, Ibáñez J, González M. Osteoartropatía hipertrófica primaria (paquidermoperiostosis). Aportación de 2 casos familiares y revisión de la literatura. Reumatol Clin. 2009;5:259–63.
- Altman RD, Tenenbaum J. Hypertrophic osteoarthropathy. In: Kelley W, Harris Jr ED, Ruddy S, Sledge C, editors. Textbook of rheumatology. 8th ed. Filadelfia: WB Saunders; 2009. p. 1606–8.
- Silveira LH, Martínez-Lavín M, Pineda C, Fonseca MC, Navarro C, Nava A. Vascular endothelial growth factor and hypertrophic osteoarthropathy. Clin Exp Rheumatol. 2000;18:57–62.
- Yacoub MH. Cervical vagotomy for pulmonary osteoarthropathy. Br J Dis Chest. 1965;59:28–31.
- Milman E, Berdon WE, Garvin JH, Cairo MS, Bessmertny O, Ruzal-Shapiro C. Periostitis secondary to interleukin-11 (Oprelvekin, Neumega) Treatment for thrombocytopenia in pediatric patients. Pediatr Radiol. 2003;33:450–2.
- Martinez-Lavin M. Digital clubbing and hypertrophic osteoarthropathy: a unifying hypothesis. J Rheumatol. 1987;14:6–8.
- Ginsburg J, Brown JB. Increased oestrogen excretion in hypertrophic pulmonary osteoarthropathy. Lancet. 1961;2:1274–6.
- Awerbuch MS, Brooks PM. Role of immune complexes in hypertrophic osteoarthropathy and nonmetastatic polyarthritis. Ann Rheum Dis. 1981;40:470–2.
- Harris AW, Harding TA, Gaitonde MD, Maxwell JD. Is clubbing a feature of the antiphospholipid antibody syndrome? Postgrad Med J. 1993;69:748–50.

- 14. Matucci-Cerinic M, Martinez-Lavin M, Rojo F, Fonseca C, Kahaleh BM. von Willebrand factor antigen in hypertrophic osteoarthropathy. J Rheumatol. 1992;19:765–7.
- Amital H, Applbaum YH, Vasiliev L, Rubinow A. Hypertrophic pulmonary osteoarthropathy: control of pain and symptoms with pamidronate. Clin Rheumatol. 2004;23:330–2.
- Jayakar BA, Abelson AG, Yao Q. Treatment of hypertrophic osteoarthropathy with zoledronic acid: case report and review of the literature. Semin Arthritis Rheum. 2011;22 [electronic publication].
- 17. Zhao X, Xu X, Guo L, Ragaz J, Guo H, Wu J, et al. Biomarker alterations with metronomic use of low-dose zoledronic acid for breast cancer patients with bone metastases and potential clinical significance. Breast Cancer Res Treat. 2010;124:733–43.
- Angel-Moreno Maroto A, Martínez-Quintana E, Suárez-Castellano L, Pérez-Arellano JL. Painful hypertrophic osteoarthropathy successfully treated with octreotide. The pathogenetic role of vascular endothelial growth factor (VEGF). Rheumatology (Oxford). 2005;44: 1326–7.