

## Reumatología Clínica



www.reumatologiaclinica.org

Images in Clinical Rheumatology

## Extensive aortic involvement in giant cell arteritis

## Compromiso aórtico extenso por arteritis de células gigantes

Pablo Finucci Curi, a,\* María Emilia Sattler, a Marcelo Chavesb

- <sup>a</sup> Sección Reumatología, Hospital San Martín, Paraná, Entre Ríos, Argentina
- <sup>b</sup> Servicio de Neurología Clínica, Hospital San Martín, Paraná, Entre Ríos, Argentina



Article history: Received 25 January 2022 Accepted 12 March 2022 Available online 2 September 2022

Giant cell arteritis (GCA) is a granulomatous vasculitis affecting the medium and large calibre arteries, most common in individuals over 50 years of age. The clinical spectrum is broad, ranging from classical manifestations such as headache, jaw claudication, visual disturbances, and polymyalgia rheumatica to various atypical manifestations. In 10%-15%, GCA affects the aorta and its branches; the aortic arch region and the thoracic aorta are the most affected areas: involvement of the entire aorta is uncommon<sup>1</sup>. On the other hand, aortic involvement has been described in more than 50% of the PET scans performed in patients with a confirmed diagnosis of GCA<sup>2</sup>. We present the case of a 69-year-old woman with no medical history who consulted due to a self-limited episode of left brachio-crural paresis, associated with a history of mandibular claudication for 15 days, asthenia, weight loss of 8 kg, and pain in the shoulder and pelvic girdle in the last month. Laboratory tests showed an increased erythrocyte sedimentation rate (ESR): 80 mm/first hour. Brain MRI, CT angiography of intracranial and extracranial vessels, echocardiography, and Doppler ultrasound of the temporal arteries showed no significant abnormalities. Because GCA was suspected, Fludeoxyglucose F18-PET (FDG-PET) imaging was requested (Fig. 1), which showed heterogeneous increase in metabolic activity in the walls of the aorta artery throughout its length, subclavian arteries, bilateral primitive carotid arteries and, to a lesser extent, bilateral primitive iliac arteries. The patient was initially treated with high doses of corticosteroids combined with methotrexate with poor response, and therefore tocilizumab was administered, showing improvement of symptoms and marked decrease in ESR. Patients with extracranial GCA often present with a non-specific clinical picture. For this reason, and due to the low sensitivity of temporal biopsy, diagnosis is usually made by PET, MRI,

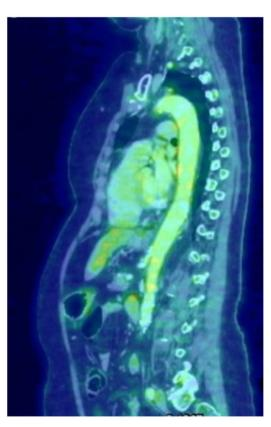

Fig. 1. PET: increased metabolic activity of the aorta artery along its entire length.

or angiotomography. The use of FDG-PET has facilitated evaluation of large vessel inflammation, with a high degree of sensitivity for detecting extracranial forms. It is the method of choice in patients

<sup>\*</sup> Corresponding author.

E-mail address: pablofinu@hotmail.com (P. Finucci Curi).

with atypical symptoms, and has proved very useful for excluding other diseases such as malignancy<sup>3</sup>. The differential diagnosis is very broad, and it can be difficult to differentiate from elderly patients with Takayasu's arteritis. In this sense, FDG-PET can be useful since in GCA the distribution of the aortic lesion is diffuse and distal, with involvement of the abdominal aorta and its descending branches, and slight morphological changes of the vascular wall, whereas in Takayasu's arteritis the distribution is segmental and there are greater morphological changes<sup>4</sup>. However, several diseases may mimic large vessel vasculitis due to the presence of constitutional symptoms or due to the formation of aneurysms or stenoses in the aorta or its branches. All causes of aortitis must be excluded. Infectious causes include mycotic aneurysms, syphilis, and mycobacterial infections. In addition, inflammation of the aortic artery may occasionally occur in ANCA-associated vasculitis, Behçet's disease, ankylosing spondylitis, sarcoidosis, Sjögren's syndrome, and IgG4 disease. Atherosclerosis should always be considered in the differential diagnosis. Finally, aortitis can be isolated and idiopathic<sup>5</sup>. Complications are aneurysm or dissection primarily of the ascending aorta, aortic arch syndrome, limb claudication, and stroke<sup>1</sup>. Treatment strategies are the same as for patients with temporal arteritis<sup>6</sup>, although the disease tends to be more refractory<sup>7</sup>.

## References

- Koster MJ, Matteson EL, Warrington KJ. Large-vessel giant cell arteritis: diagnosis, monitoring and management. Rheumatology (Oxford). 2018;57 suppl\_2:ii32-42, http://dx.doi.org/10.1093/rheumatology/kex424.
- Martínez-Rodríguez I, Jiménez-Alonso M, Quirce R, Jiménez-Bonilla J, Martínez-Amador N, de Arcocha-Torres M, et al. <sup>18</sup>F-FDG PET/CT in the follow-up of large-vessel vasculitis: a study of 37 consecutive patients. Semin Arthritis Rheum. 2018;47:530-7, http://dx.doi.org/10.1016/j.semarthrit.2017.08.009.
- 3. Prieto-Peña D, Castañeda S, Martínez-Rodríguez I, Atienza-Mateo B, Blanco R, González-Gay M. Imaging tests in the early diagnosis of giant cell arteritis. J Clin Med. 2021;10:3704, http://dx.doi.org/10.3390/jcm10163704.
- Chen Z, Zhao Y, Wang Q, Li Y, Li H, Zhou Y. Imaging features of 18F-FDG PET/CT in different types of systemic vasculitis. Clin Rheumatol. 2022, http://dx.doi.org/10.1007/s10067-021-06039-1.
- Keser G, Aksu K. Diagnosis and differential diagnosis of large-vessels vasculitides. Rheumatol Int. 2019;39:169–85, http://dx.doi.org/10.1007/s00296-018-4157-3.
- Hellmich B, Agueda A, Monti S, Buttgereit F, Boysson H, Brouwer E, et al. 2018 Update of the EULAR recommendations for the management of large vessel vasculitis. Ann Rheum Dis. 2020;79:19–30, http://dx.doi.org/10.1136/annrheumdis-2019-215672.
- Muratore F, Kermani TA, Crowson CS, Green AB, Salvarani C, Matteson EL, et al. Large-vessel giant cell arteritis: a cohort study. Rheumatology (Oxford). 2015;54:463-70, http://dx.doi.org/10.1093/rheumatology/keu329.