

# Reumatología Clínica



www.reumatologiaclinica.org

## Original article

## Does post-COVID reactive arthritis exist? Experience of a tertiary care centre with a review of the literature



Atanu Pal<sup>a,1</sup>, Rashmi Roongta<sup>b,1</sup>, Sumantro Mondal<sup>b</sup>, Debanjali Sinha<sup>c</sup>, Pradyot Sinhamahapatra<sup>b</sup>, Alakendu Ghosh<sup>b</sup>, Arghya Chattopadhyay<sup>b,\*</sup>

- <sup>a</sup> Department of Nephrology, Institute of Post Graduate Medical Education and Research, Kolkata, India
- <sup>b</sup> Department of Clinical Immunology and Rheumatology, Institute of Post Graduate Medical Education and Research, Kolkata, India
- <sup>c</sup> Department of Clinical Immunology and Rheumatology, Institute of Neurosciences, Kolkata, India

## ARTICLE INFO

Article history: Received 4 December 2021 Accepted 6 March 2022

Keywords: COVID-19 reactive arthritis Post COVID-19 arthritis Post COVID-19 ReA

#### ABSTRACT

*Background*: Rheumatological manifestations following COVID-19 are various, including Reactive Arthritis (ReA), which is a form of asymmetric oligoarthritis mainly involving the lower limbs, with or without extra-articular features. The current case series describes the clinical profile and treatment outcome of 23 patients with post-COVID-19 ReA.

Methods: A retrospective, observational study of patients with post-COVID-19 arthritis over one year was conducted at a tertiary care centre in India. Patients (n = 23) with either a positive polymerase chain reaction test for SARS-CoV2 or an anti-COVID-19 antibody test were included. Available demographic details, musculoskeletal symptoms, inflammatory markers, and treatment given were documented. Results: Sixteen out of 23 patients were female. The mean age of the patients was 42.8 years. Nineteen patients had had symptomatic COVID-19 infection in the past. The duration between onset of COVID-19 symptoms and arthritis ranged from 5 to 52 days with a mean of 25.9 days. The knee was the most involved joint (16 out of 23 cases). Seven patients had inflammatory lower back pain and nine had enthesitis. Most patients were treated with non-steroidal anti-inflammatory drugs (NSAIDs) and steroids – either depot injection or a short oral course. Three patients required treatment with hydroxychloroquine and methotrexate which were eventually stopped. No relapse was reported in any of the patients.

*Conclusion:* On combining our data with 21 other case reports of ReA, a lower limb predominant, oligoarticular, asymmetric pattern of arthritis was seen with a female preponderance. The mean number of joints involved was 2.8. Axial symptoms and enthesitis were often coexistent. Treatment with NSAIDs and intra-articular steroids was effective. However, whether COVID-19 was the definitive aetiology of the arthritis is yet to be proven.

© 2022 Elsevier España, S.L.U. and Sociedad Española de Reumatología y Colegio Mexicano de Reumatología. All rights reserved.

## ¿Existe la artritis reactiva post-COVID?: experiencia de un centro de tercer nivel de atención con revisión de la literatura

RESUMEN

Palabras clave: Artritis reactiva por COVID-19 Artritis post-COVID-19 Artritis reactiva post-COVID-19 Antecedentes: Las manifestaciones reumatológicas posteriores al COVID-19 son diversas, entre ellas, la artritis reactiva, que es una forma de oligoartritis asimétrica que afecta principalmente a los miembros inferiores, con o sin características extraarticulares. La serie de casos actual describe el perfil clínico y el resultado del tratamiento de 23 pacientes con artritis reactiva posterior a COVID-19.

Corresponding author.

E-mail address: dr.a.chattopadhyay@gmail.com (A. Chattopadhyay).

<sup>&</sup>lt;sup>1</sup> Dr. Atanu Pal and Dr. Rashmi Roongta contributed equally to this paper.

*Métodos*: Se realizó un estudio observacional retrospectivo de pacientes con artritis post-COVID-19 durante un año en un centro de atención terciaria en India. Se incluyeron pacientes (n = 23) con una prueba de reacción en cadena de la polimerasa positiva para SARS-CoV-2 o una prueba de anticuerpos anti-COVID-19. Se documentaron los detalles demográficos disponibles, los síntomas musculoesqueléticos, los marcadores inflamatorios y el tratamiento administrado.

Resultados: Dieciséis de los 23 pacientes eran mujeres. La edad media de los pacientes fue de 42,8 años. Diecinueve pacientes habían tenido infección sintomática por COVID-19 en el pasado. La duración entre el inicio de los síntomas de COVID-19 y la artritis osciló entre 5 y 52 días, con una media de 25,9 días. La rodilla fue la articulación más comúnmente involucrada (16 de 23 casos). Siete pacientes tenían dolor lumbar inflamatorio y 9 tenían entesitis. La mayoría de los pacientes fueron tratados con medicamentos antiinflamatorios no esteroideos y esteroides, ya fuera una inyección de depósito o un ciclo oral corto. Tres pacientes requirieron tratamiento con hidroxicloroquina y metotrexato, que finalmente se suspendieron. No se reportaron recaídas en ninguno de los pacientes.

Conclusión: Al combinar nuestros datos con otros 21 informes de casos de artritis reactiva, se observó un patrón de artritis oligoarticular asimétrico predominante en las extremidades inferiores con predominio femenino. El número medio de articulaciones afectadas fue de 2,8. A menudo coexistían síntomas axiales y entesitis. El tratamiento con antiinflamatorios no esteroideos y esteroides intraarticulares fue eficaz. Sin embargo, aún no se ha demostrado si el COVID-19 fue la etiología definitiva de la artritis.

© 2022 Elsevier España, S.L.U.

 $y\,Sociedad\,Espa\~no la\,e\,Reumatolog\'ia\,y\,Colegio\,Mexicano\,de\,Reumatolog\'ia.\,Todos\,los\,derechos\,reservados.$ 

#### Introduction

Immune-mediated manifestations of Corona Virus Disease-19 (COVID-19) have been reported, among which vasculitis, antiphospholipid antibody syndrome, myositis, lupus, and arthritis are the major rheumatological ones. 1 Mechanisms underlying the development of immune-mediated inflammatory diseases like reactive arthritis (ReA) after COVID-19 infection are yet to be elucidated properly. Transient virus-mediated immunosuppression along with high cytokine levels, especially interleukin-17, which is elevated in ReA, may be responsible for the development of ReA.<sup>2,3</sup> Humoral response to viral particles acting as antigens and deposition of these immune complexes within the joints might be responsible for the development of arthritis.<sup>4</sup> Molecular mimicry is also another mechanism proposed in the pathogenesis of viral arthritis and COVID-19 related immunological consequences (but not arthritis specifically).<sup>5</sup> However, further studies on pathomechanisms of arthrogenicity of coronavirus are required.

ReA is a form of asymmetric oligoarthritis mostly involving the lower limbs, with or without extra-articular features, usually predated by an infection of the gastrointestinal or urogenital tract. Symptoms develop 1-3 weeks after the infection and apart from arthritis, conjunctivitis, dactylitis, enthesitis, and inflammatory lower back pain may occur. Classically, ReA is known to occur after bacterial infections like Chlamydia, 6 ReA can rarely be associated with streptococcal, staphylococcal, and even chlamydial respiratory infections.<sup>7,8</sup> To the best of our knowledge, ReA triggered by respiratory viral infections have not been reported in the pre-coronavirus era. Viral infections can be associated with musculoskeletal symptoms in the acute phase, but the development of ReA is rare. Since the emergence of coronavirus in late 2019, a few case reports of ReA after COVID-19 infection have been reported.<sup>4,9–27</sup> Amongst inflammatory arthritis, other reported conditions after COVID-19 infection is rheumatoid arthritis and seronegative spondyloarthropathy.<sup>28</sup>

Here, we present a case series of ReA after a definitive COVID-19 infection.

## Methods

A retrospective study of patients presenting with oligo or polyarthritis to the Rheumatology outpatient department of a tertiary care centre from June 2020 to February 2021 was conducted. As there are no definitive criteria for diagnosing reactive

arthritis, it was diagnosed based on the clinical presentation of arthritis following a documented COVID-19 infection. Cases were collected based on author recall and review of the database. Patients diagnosed with rheumatoid arthritis, spondyloarthropathy, psoriatic arthritis, gout, Systemic lupus erythematosus (SLE), osteoarthritis was excluded. Patients were prior history of arthritis were excluded. Patients who tested positive for Antinuclear Antibody, Rheumatoid Factor, anti-Cyclic Citrullinated Peptide were excluded. Only patients with a documented history of COVID-19 illness [by Polymerase Chain Reaction (PCR) testing] 1-8 weeks before symptoms or those with positive COVID-19 antibody test (done at the discretion of the treating physician) were included. The COVID-19 antibody test comprised of antibody Immunoglobulin (Ig) G measured by chemiluminescent microparticle assay and total antibodies (IgG and IgM) using electrochemiluminescence immunoassay. The cut off indices for these tests were 1.4 and 1 respectively. None of the patients had been previously vaccinated against COVID-19. Patients with a history suggestive of reactive arthritis but without documented evidence of COVID-19 (both PCR and antibody-negative) were excluded. Available demographic details and information on the number and pattern of joints (with clinical synovitis) involved, inflammatory markers and treatment were collected. For patients where a doubt regarding synovitis in a particular joint existed, an ultrasound examination was performed to confirm the same. Patients were questioned about a relapse of symptoms on follow up visits. Ethical clearance has been obtained for the study from the Institutional ethical committee (IPGME&R Research Oversight Committee; IPGME&R/IEC/2021/558; dated 28th September 2021).

#### Results

A total of 23 patients fulfilled the inclusion criteria. The available demographic details, details of COVID-19 serology, and musculoskeletal symptoms are given in Table 1.

Sixteen out of 23 patients were female. The age of the patients ranged from 19 to 69 years (mean  $42.8\pm14.1$  years). Nineteen patients had a past history of symptoms suggestive of COVID-19, with fever being the commonest symptom, present in all patients. Only 2 patients required hospitalisation for the management of COVID-19 (patients 2, and 3). Four patients had no definitive symptom of COVID-19 but antibody tests were ordered by the treating physician because of similarity of symptoms with patients with documented preceding COVID-19 infection. In patients with prior

 Table 1

 Demographic and clinical characteristics of 14 patients with post COVID ReA.

_
a
ø.
=
=
-
Ξ
7
5
, ~
$\circ$
$\overline{}$
Г
Э
$\overline{}$
_
ŗŒ

	Treatment received	NSAIDs, oral steroids	NSAIDs	NSAIDs, IACS	NSAIDs	NSAIDs	NSAIDs	NSAIDs	NSAIDs, oral steroids, hydroxychl- oroquine	NSAIDs
	Other associated symptoms	1	1	I	Bilateral conjunc- tivitis	ı	1	1		ı
	/ Enthesitis (site)	No	No	0 V	Yes (Bilateral Achilles tendinitis)	0 N	o Z	Yes (left Achilles tendinitis)	No	Yes (Left Achilles
	Inflammatory Iower back pain	No	No	Yes	Yes	o Z	N	No	o Z	No
	No. of joints involved	4	2	4	رى نام	E	4	1	7	-
	Joints involved	Bilateral knees and ankles	Left knee, right ankle	Left ankle, right knee, bilateral	Bilateral wrists, right knee and ankle,	Left wrist and shoulder,	Left ankle, right 2nd MCP and PIP, left 3rd MCP	Left knee	Bilateral wrists, knees, ankles and left shoulder	Left ankle
	CRP (normal value)	(9>) 98	12 (<6)							21 (<6)
	COVID antibody positivity	Not checked	Not checked	Yes	Not checked	Not checked	Not checked	Not checked	Not checked	Not
	PCR positive	Yes	Yes	Yes	Yes	Yes	Yes	Yes	Yes	Yes
	Days between onset of COVID and articular symptoms	42	22	18	45	30	21	52	30	28
	Comorbidities History of COVID	Yes	Yes	Yes	Yes	Yes	Yes	Yes	Hypertension Yes	Yes
		I	ı	I	I	I	I	ı	Hypert	I
	Sex	н	Σ	Σ	ĬŢ.	ш	Σ	Щ	Ī	Σ
(naniii)	o. Age	35	36	20	21	48	45	26	56	34
I able I (continued)	Patient no.	15	16	17	18	19	20	21	22	23

CRP, C-reactive protein; F, female; IgG, immunoglobulin G; M, male; MCP, metacarpophalangeal; NSAIDs, non-steroidal anti-inflammatory drugs; PCR, polymerase chain reaction.

Reumatología Clínica 19 (2023) 67-73

**Table 2**Demographic and clinical characteristics of 21 reported cases of post COVID ReA.

Author	Age	Sex	Documented COVID	Duration between COVID and articular symptoms	Joints involved	No. of joints involved	CRP	Treatment
Yokogawa et al. <sup>4</sup>	57	M	Yes	17	Left wrist, right shoulder, bilateral knees	4	4.8 mg/dL	Spontaneous resolution
Parisi et al. <sup>9</sup>	58	F	Yes	25	Ankle arthritis, Achilles tendinitis	1	7.36 mg/L (0-5)	NSAIDs
Ono et al. <sup>10</sup>	50s	M	Yes	22	Bilateral ankles, right Achilles tendinitis	2	7.4 mg/dL (0-0.14)	NSAIDs, IACS
Waller et al. <sup>11</sup>	16	F	Yes	14	MCPs, wrists, shoulders, hips, knees	-	<1	-
Jali <sup>12</sup>	39	F	Yes	21	DIP, PIP of hands	_	Normal	NSAIDs
Coath et al. 13	53	M	Yes	_	Inflammatory back pain	_	13 mg/l (<10)	IM steroids, NSAIDs
Liew et al.14	47	M	Yes	3	Right knee	1	5 61 ( - 7	NSAIDs, IACS
Saricaoglu et al. <sup>15</sup>	73	M	Yes	22	Left 1st MTP, bilateral PIP and DIP of toes	5	Markedly elevated	NSAIDs
Danssaert et al. <sup>16</sup>	37	F	Yes	12	Right hand (tenosynovitis)	-	Normal	Opioids, topical NSAIDs
Fragata et al.17	41	F	Yes	28	PIP, DIP, MCP	_	Normal	Oral steroids, NSAIDs
Gasparotto et al. <sup>18</sup>	60	M	Yes	32	Right ankle, knee, hip	3	237 mg/dL (<6)	NSAIDs
Hønge et al. <sup>19</sup>	53	M	Yes	21	Right knee, both ankles and the lateral side of the left foot	3	327 mg/dL	NSAIDs, oral steroid
Kocyigit et al. <sup>20</sup>	53	F	Yes	29	Left knee	1	10.8 mg/dL (<10 mg/dL)	NSAIDs
Schenker et al. <sup>21</sup>	65	F	Yes	10	Bilateral knees, ankles and wrists	6	34.7 mg/dL	Prednisolone
Di Carlo et al. <sup>22</sup>	55	M	Yes	37	Right ankle	1	5.6 mg/dL	Methylprednisolone
Hasbani et al. <sup>23</sup>	25	M	Yes	19	Inflammatory back pain, left ankle and right elbow	2	207 mg/L	Oral prednisolone, sulphasalazine
Hasbani et al. <sup>23</sup>	57	M	Yes	30	Left wrist	1	28.9 mg/L	Oral prednisolone, NSAIDs
Sureja et al. <sup>24</sup>	27	F	Yes	14	Bilateral knees, ankles, midfoot, right wrist, MCPs,PIPs	Approximately 10	-	NSAIDs
Shokraee et al. <sup>25</sup>	58	F	Yes	15	Right hip	1	6.5 mg/L	NSAID, prednisolone
Gibson et al. <sup>26</sup>	37	M	Yes	35	Bilateral wrists and PIPs	Approximately 5	25 mg/dL (5 mg/dL)	Oral prednisolone and NSAIDs
Ghauri et al. <sup>27</sup>	34	M	Yes	15	Right knee	1	Elevated	NSAID, IACS

CRP, C-reactive protein; DIP, distal interphalangeal; F, female; IACS, intra-articular corticosteroids; M, male; MCP, metacarpophalangeal; MTP, metatarsophalangeal; NSAIDs, non-steroidal anti-inflammatory drugs; PCR, polymerase chain reaction; PIP, proximal interphalangeal.

symptoms, the duration between onset of fever and arthritis ranged from 5 to 52 (n = 19) days with a mean of 25.9 ( $\pm$  12.8) days. Knee was the most commonly involved joint. Knee joint involvement was seen in 16 out of 23 patients, and bilateral knee joint was affected in 9 out of those 16 cases. Ankles were involved in 15 and wrists in 7 out of 23 patients. Seven patients had inflammatory low back pain fulfilling the Assessment of SpondyloArthritis international Society criteria<sup>29</sup> and 9 had enthesitis. The Achilles tendon was the most common site of enthesitis followed by chest wall enthesitis. Amongst other features of reactive arthritis, only bilateral conjunctivitis was present in one patient. Most patients were treated with Non-Steroidal Anti-Inflammatory Drugs (NSAIDs) and steroids (either depot injection or a short oral course). Three patients required prolonged treatment - two with hydroxychloroquine (HCQ) 5 mg/kg/day and one with methotrexate 15 mg/week because of persistent joint pain after steroid tapering. HCQ was discontinued after 4 months and methotrexate after 5 months of treatment. There was no relapse of symptoms in any of the abovementioned patients.

## Discussion

COVID-19 associated rheumatological complaints include myalgia, arthralgia and fatigue which can occur either during or after the infection. Arthritis occurring a few days after recovery has been reported in the form of ReA, acute arthritis or post-viral arthritis. However, apart from the serologic evidence of past COVID-19 infection, the attribution of the arthritis to COVID-19 is partly

speculative and cannot be done beyond doubt. It is also possible that the arthritis is a part of a prolonged COVID infection-called as post-acute COVID-19 syndrome. In our series, 23 patients presented with arthritis after a documented COVID-19 infection. Twenty-one cases of arthritis after COVID-19 are reported in the literature<sup>4,9–27</sup> (Table 2).

Out of these 21 cases, 12 were male and 9 were female. However, in our cohort, a majority of the patients (16 out of 23) were women. The age group of previously reported 21 patients varied from 16 to 73 years which was similar to what was reported by us. The duration between onset of COVID-19 symptoms and arthritis symptoms varied from 3 to 37 days. Although the patient who developed symptoms in 3 days was concurrently positive for COVID-19, the authors state that he might have been tested later in the course of his disease as evidenced by the high Cycle threshold value in RT-PCR. 15

From the pooled data available from 44 patients (23 from our cohort and 21 from previous reports), 25 were female and 19 were male. The mean age of the population was  $45 \pm 14.24$  years. The mean number of days from the onset of COVID-19 symptoms to the onset of arthritis was (n = 39) was  $23.4 \pm 11.16$  days.

The pattern of joint involvement in the 21 reported cases<sup>4,9–27</sup> showed arthritis affecting knees and ankles in 9 and 8 patients respectively (shown in Fig. 1).

Small joints of the hands were involved in 7 of the 21 reported cases. Few cases were limited to arthritis of the small joints of the hands or feet 12,15–17 which is unusual in reactive arthritis. Our series showed a lower limb predominant arthritis with only three

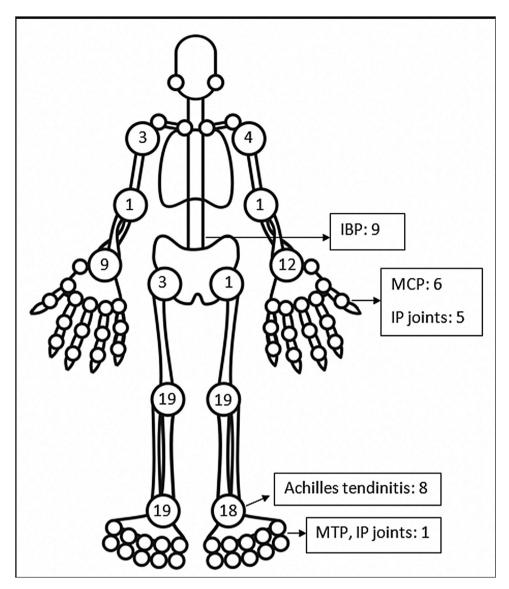

Fig. 1. Frequency of joint involvement in post-COVID ReA patients.

patients having arthritis of the small joints of the hand. Out of the total 42 cases of ReA with peripheral arthritis following COVID-19 patients, 29 (69.05%) had oligoarthritis with involvement of fewer than 5 joints, and 13 (30.2%) had polyarthritis. One case had only inflammatory low back pain (IBP) with no articular involvement  $^{13}$  and another had right-hand tenosynovitis.  $^{16}$  Eleven patients had monoarthritis. On reviewing the pooled data, the exact number of joints involved were available for 36 patients. The mean number of joints involved was  $2.8\pm1.7$ . An asymmetric pattern of joint involvement is typical of ReA, and we found that out of 40 patients with information about symmetricity of joint peripheral joint involvement, 27 had asymmetric arthritis and 34 had symmetric arthritis.

IBP was present in 7 of our patients and two in the rest of the reported cases (who were also Human Leucocyte Antigen-B27 (HLA-B27) positive). <sup>13,23</sup> Of the reported cases in which HLA-B27 was tested, 4 patients tested positive. <sup>13,21,23</sup> A Magnetic Resonance Imaging (MRI) of the sacroiliac joints and an HLA-B27 test could have added an informative aspect to the management and follow up of these patients. Enthesitis involving the chest wall and Achilles' tendons was present in 11 out of 44 patients. Enthesitis and IBP were coexistent in 5 patients. This leads us to believe

that these patients might be a group susceptible to developing spondyloarthropathy. These patients will be kept under surveillance. The low incidence of back pain and enthesitis reported in the case reports might be due to the prompt response to NSAIDs given for arthritis or due to steroids which the patient might have received for COVID-19.

The level of C-Reactive Protein (CRP) was normal in some and elevated in some patients. Most of the patients were treated with NSAIDs and/or either intra-articular corticosteroid (IACS) injection or systemic steroids. One of our patients (Patient No. 13) had a diffuse erythematous, maculopapular, non- pruritic rash during the presentation which resolved subsequently (Supplementary Fig. S1) and another had bilateral conjunctivitis. Other symptoms associated with ReA like balanitis, and urethritis were absent in our patients but one case report had balanitis. <sup>15</sup>

Certain limitations of our study need to be addressed. The small sample size of 23 patients was due to the inability to test for COVID-19 antibodies in some patients with suspected post-COVID-19 ReA. The patients were recruited by the author recall posing the issue of recall bias. Testing for HLA-B-27 and MRI of sacroiliac joints for patients with inflammatory back pain was not done. Infections causing ReA like Yersinia, Salmonella, Shigella could not be

definitively ruled out, although the patients were questioned for a preceding history of a urinary tract infection or gastroenteritis. The possibility of the symptoms being an initial manifestation of other inflammatory arthritides cannot be conclusively ruled out without long term follow up of these patients. Synovial fluid analysis was not done for any of the patients, hence it was not possible to completely rule out crystal arthropathy. To conclude definitively that COVID-19 is responsible for the arthritis in these patients is difficult and is a hypothesis pending to be proven. Despite these limitations, this is probably the largest case series describing ReA following COVID-19 infection to date. Further studies are required to gather more knowledge regarding post-COVID-19 reactive arthritis.

## Conclusion

Herein, we report 23 cases of reactive arthritis after COVID-19 infection. On combining this data with other 21 reported cases of ReA we found that it occurred more commonly in females. A lower limb predominant, oligoarticular, asymmetrical pattern was common, although involvement of the small joints has also been adequately reported. The mean number of joints involved in all patients was 3. Axial symptoms and enthesitis were present and often coexistent. Treatment with NSAIDs and intra-articular steroids lead to successful resolution in most cases.

#### **Authors' contributions**

RR: collected patient data and materials, writing-original draft, literature search; AP: collected patient data and materials, review and editing; SM: collected patient data and materials, writing-original draft, DS: collected patient data and materials, writing-original draft, AG: review and editing, AC: collected patient data and materials, conceptualisation, review and editing

## **Ethics approval**

Ethical clearance obtained from Institutional ethical committee (IPGME&R Research Oversight Committee; IPGME&R/IEC/2021/558; dated 28th September, 2021).

## Data availability statement

The data underlying this article are available in the article and its online supplementary material.

## Sources of funding

No specific funding was received from any bodies in to carry out the work described in this article.

## **Conflicts of interest**

None of the study authors has any conflicts of interest to declare.

## Acknowledgements

Not applicable.

#### Appendix A. Supplementary data

Supplementary data associated with this article can be found, in the online version, at doi:10.1016/j.reuma.2022.03.004.

#### References

- Ramos-Casals M, Brito-Zerón P, Mariette X. Systemic and organ-specific immune-related manifestations of COVID-19. Nat Rev Rheumatol. 2021;17:315-32.
- 2. García LF. Immune response, inflammation, and the clinical spectrum of COVID-19. Front Immunol. 2020;11:1441.
- 3. Singh AK, Misra R, Aggarwal A. Th-17 associated cytokines in patients with reactive arthritis/undifferentiated spondyloarthropathy. Clin Rheumatol. 2011;30:771-6.
- 4. Yokogawa N, Minematsu N, Katano H, Suzuki T. Case of acute arthritis following SARS-CoV-2 infection. Ann Rheum Dis. 2020, annrheumdis-2020-218281.
- Cappello F, Gammazza AM, Dieli F, de Macario, Macario AJ. Does SARS-CoV-2 trigger stress-inducedautoimmunity by molecular mimicry? A hypothesis. J Clin Med. 2020;9:2038. Published 2020 Jun 29.
- Selmi C, Gershwin ME. Diagnosis and classification of reactive arthritis. Autoimmun Rev. 2014;13:546–9.
- 7. Valtonen VV, Leirisalo M, Pentikäinen PJ, Räsänen T, Seppälä I, Larinkari U, et al. Triggering infections in reactive arthritis. Ann Rheum Dis. 1985;44:399–405.
- Hannu T, Puolakkainen M, Leirisalo-Repo M. Chlamydia pneumoniae as a triggering infection in reactive arthritis. Rheumatology (Oxford). 1999;38:411–4.
- Parisi S, Borrelli R, Bianchi S, Fusaro E. Viral arthritis and COVID-19. Lancet Rheumatol. 2020;2:e655–7.
- Ono K, Kishimoto M, Shimasaki T, Uchida H, Kurai D, Deshpande GA, et al. Reactive arthritis after COVID-19 infection. RMD Open. 2020;6:e001350.
- Waller R, Price E, Carty S, Ahmed A, Collins D. EP01 post COVID-19 reactive arthritis. Rheumatol Adv Pract. 2020;4 Suppl. 1:rkaa052. Published 2020 Nov 3.
- Jali I. Reactive arthritis after COVID-19 infection. Cureus. 2020;12:e11761. Published 2020 Nov 28.
- 13. Coath FL, Mackay J, Gaffney JK. Axial presentation of reactive arthritis secondary to COVID-19 infection. Rheumatology (Oxford). 2021;60:e232–3.
- Liew IY, Mak TM, Cui L, Vasoo S, Lim XR. A case of reactive arthritis secondary to coronavirus disease 2019 infection. J Clin Rheumatol. 2020;26:233.
- Saricaoglu EM, Hasanoglu I, Guner R. The first reactive arthritis case associated with COVID-19. J Med Virol. 2021;93:192–3.
- Danssaert Z, Raum G, Hemtasilpa S. Reactive arthritis in a 37-year-old female with SARS-CoV2 infection. Cureus. 2020;12:e9698. Published 2020 Aug 12.
- Fragata I, Mourão AF. Coronavirus Disease 19 (COVID-19) complicated with postviral arthritis. Acta Reumatol Port. 2020;45:278–80.
- 18. Gasparotto M, Framba V, Piovella C, Doria A, Iaccarino L. Post-COVID-19 arthritis: a case report and literature review. Clin Rheumatol. 2021;40:3357–62.
- Hønge BL, Hermansen MF, Storgaard M. Reactive arthritis after COVID-19. BMJ Case Rep. 2021;14:e241375.
- Kocyigit BF, Akyol A. Reactive arthritis after COVID-19: a case-based review. Rheumatol Int. 2021;41:2031–9.
- Schenker HM, Hagen M, Simon D, Schett G, Manger B. Reactive arthritis and cutaneous vasculitis after SARS-CoV-2 infection. Rheumatology (Oxford). 2021;60:479–80.
- 22. Di Carlo M, Tardella M, Salaffi F. Can SARS-CoV-2 induce reactive arthritis? Clin Exp Rheumatol. 2021;39 Suppl. 128:25-6.
- El Hasbani G, Jawad A, Uthman I. Axial and peripheral spondyloarthritis triggered by sars-cov-2 infection: a report of two cases. Reumatismo. 2021;73:59–63.
- Sureja NP, Nandamuri D. Reactive arthritis after SARSCoV-2 infection. Rheumatol Adv Pract. 2021;5:rkab001.
- Shokraee K, Moradi S, Eftekhari T, Shajari R, Masoumi M. Reactive arthritis in the right hip following COVID-19 infection: a case report. Trop Dis Travel Med Vaccines. 2021:7:18.
- Gibson M, Sampat K, Coakley G. A self-limiting symmetrical polyarthritis following COVID-19 infection. Rheumatol Adv Pract. 2020.
- Ghauri IG, Mukarram MS, Ishaq K, Riaz SU. Post COVID19 reactive arthritis: an emerging existence in the spectrum of musculoskeletal complications of SARS-CoV-2 infection. I Clin Stud Med Case Rep. 2020:7:101.
- 28. Zacharias H, Dubey S, Koduri G, D'Cruz D. Rheumatological complications of Covid 19. Autoimmun Rev. 2021;20:102883.
- 29. Sieper J, van der Heijde D, Landewé R, Brandt J, Burgos-Vagas R, Collantes-Estevez E, et al. New criteria for inflammatory back pain in patients with chronic back pain: a real patient exercise by experts from the Assessment of Spondy-loArthritis international Society (ASAS). Ann Rheum Dis. 2009;68:784–8.
- Ciaffi J, Meliconi R, Ruscitti P, Berardicurti O, Giacomelli R, Ursini F. Rheumatic manifestations of COVID-19: a systematic review and meta-analysis. BMC Rheumatol. 2020;4:65. Published 2020 Oct 28.